

Pulmonary Renal Syndromes



Dr. Ahmed Mohammed Abd El Wahab

Lecturer of Internal Medicine
(Nephrology)

What do the lungs and kidneys have in common?



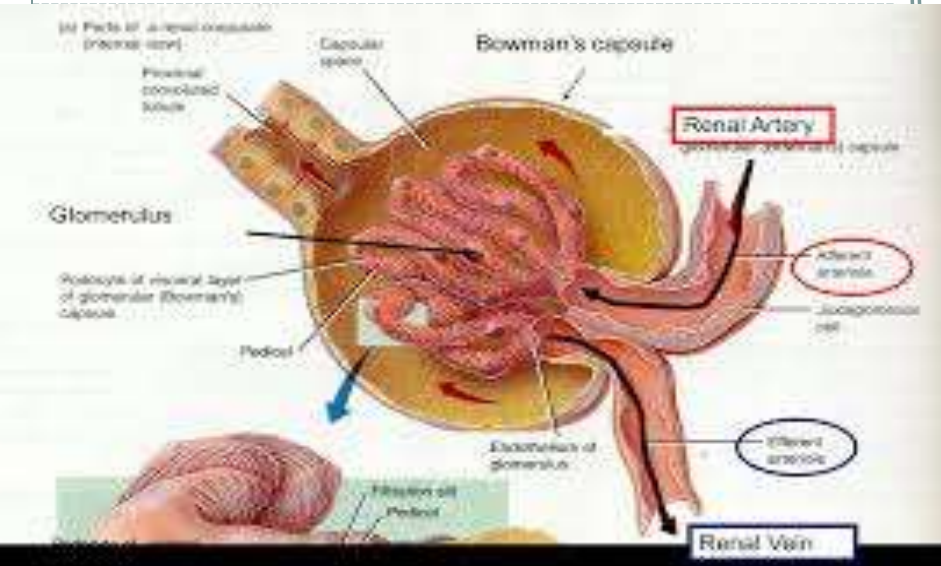

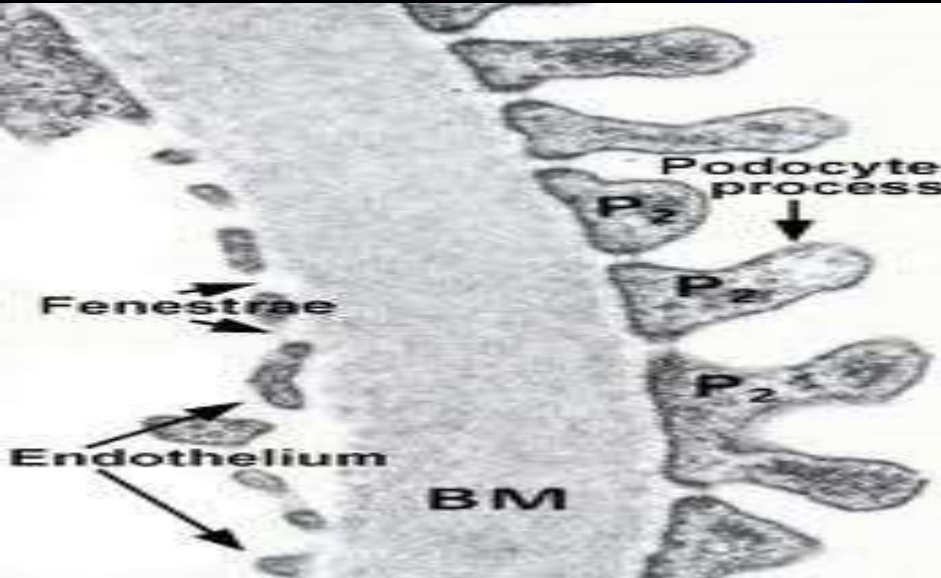

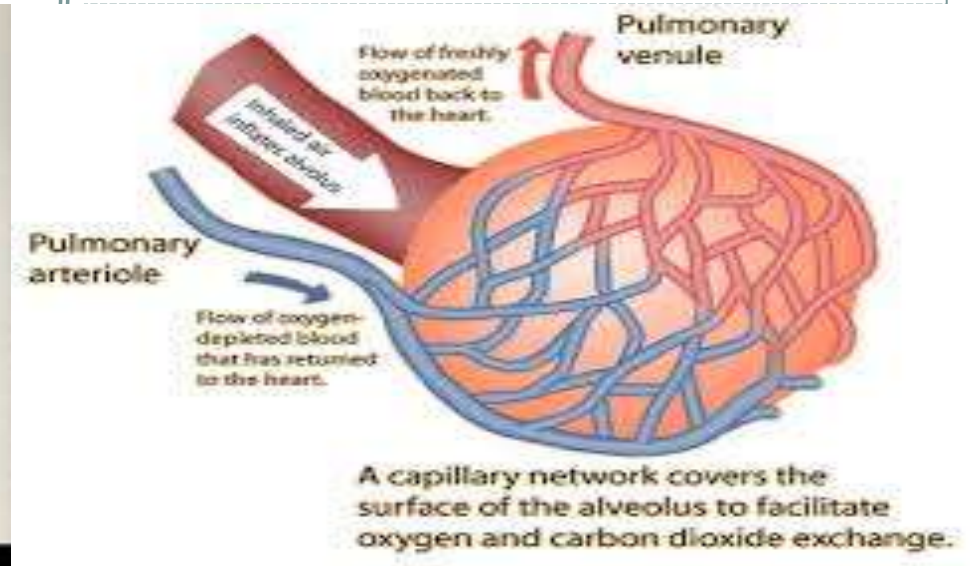

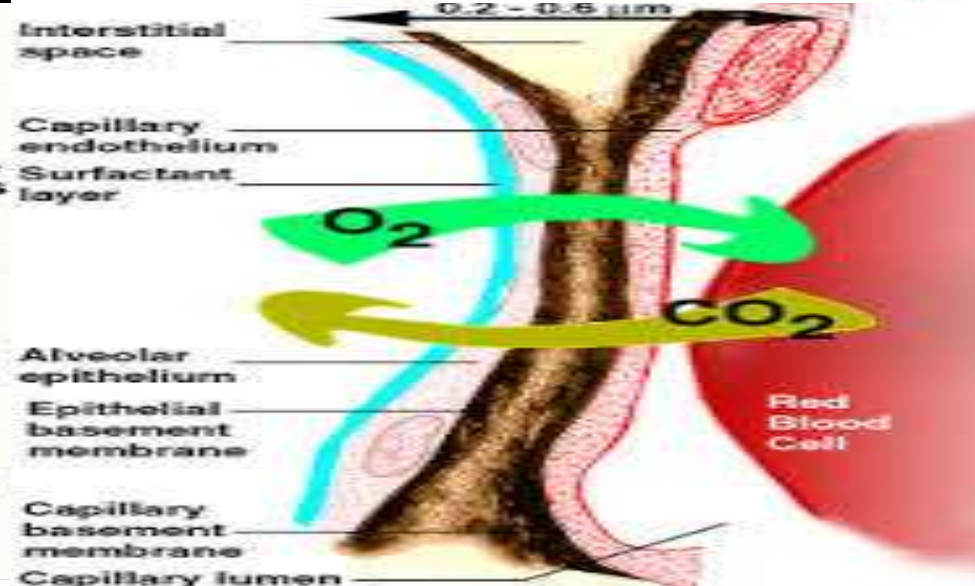

The basic pathology



- Focal proliferative glomerulonephritis.
- Fibrinoid necrosis is frequently seen.
- Microvascular thrombi.
- Extensive crescent formation.
- Interstitial infiltration, fibrosis and tubular atrophy are poor prognostic factors.
- Necrotizing granulomas and small-vessel vasculitis are rare findings.

Pulmonary-renal syndromes

Clinical entities classified according to the pathogenetic mechanism involved

Pulmonary-renal syndrome associated with anti-GBM antibodies: Goodpasture's syndrome

Pulmonary-renal syndrome in ANCA-positive systemic vasculitis

Wegener's granulomatosis

Microscopic polyangiitis

Churg-Strauss syndrome

Other vasculitis

Pulmonary-renal syndrome in ANCA-negative systemic vasculitis

Henoch-Schönlein purpura

Mixed cryoglobulinaemia

Behçet's disease

IgA nephropathy

ANCA-positive pulmonary-renal syndrome without systemic vasculitis: idiopathic pulmonary-renal syndrome

Pauci-immune necrotic glomerulonephritis and pulmonary capillaritis

Pulmonary-renal syndrome in drug-associated ANCA-positive vasculitis

Propylthiouracil

D-Penicillamine

Hydralazine

Allopurinol

Sulfasalazine

Pulmonary-renal syndrome in anti-GBM-positive and ANCA-positive patients

Pulmonary-renal syndrome in autoimmune rheumatic diseases (immune complexes and/or ANCA mediated)

Systemic lupus erythematosus

Scleroderma (ANCA?)

Polymyositis

Rheumatoid arthritis

Mixed collagen vascular disease

Pulmonary-renal syndrome in thrombotic microangiopathy

Antiphospholipid syndrome

Thrombotic thrombocytopenic purpura

Infections

Neoplasms



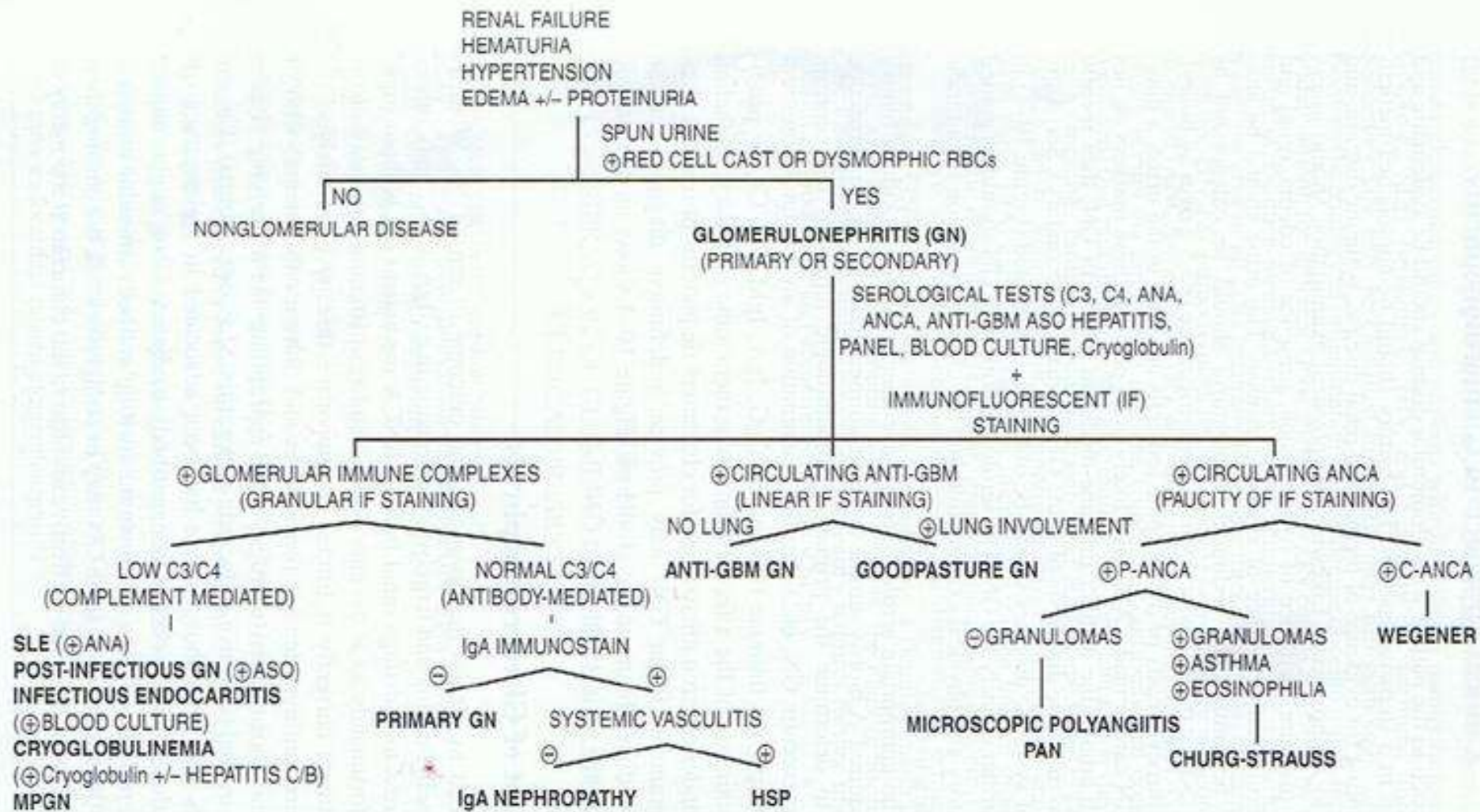

C ANCA above

P ANCA below



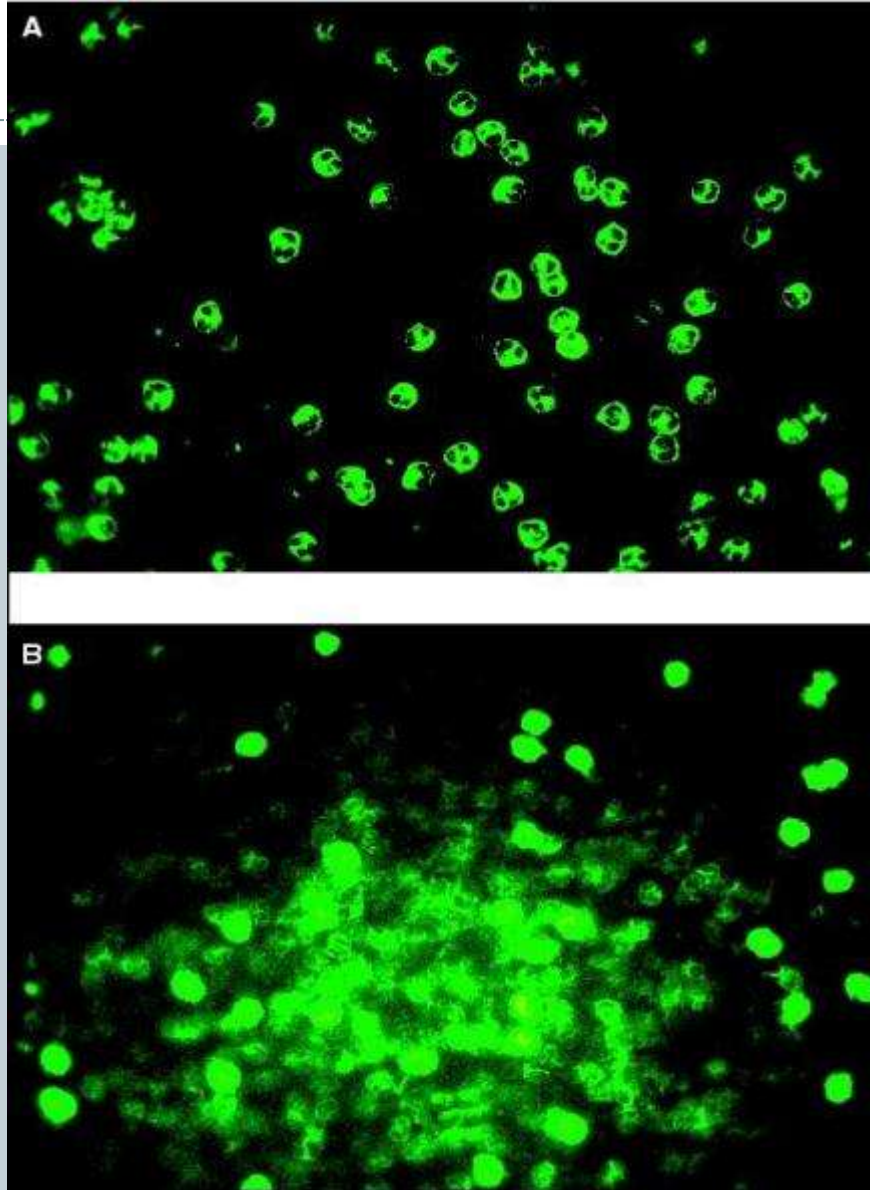

Wegener's Granulomatosis

- Necrotizing Vasculitis of SMALL VESSELS (arterioles AND veins) .



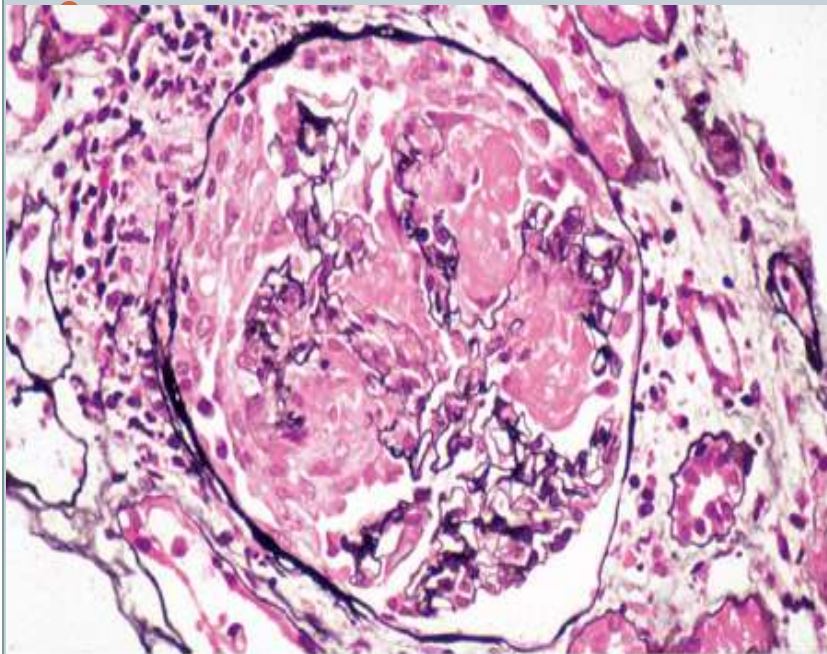

Source: Fauci AS, Kasper DL, Braunwald E, Hauser SL, Longo DL, Jameson JL, Loscalzo J: *Harrison's Principles of Internal Medicine*, 17th Edition: <http://www.accessmedicine.com>

Copyright © The McGraw-Hill Companies, Inc. All rights reserved.



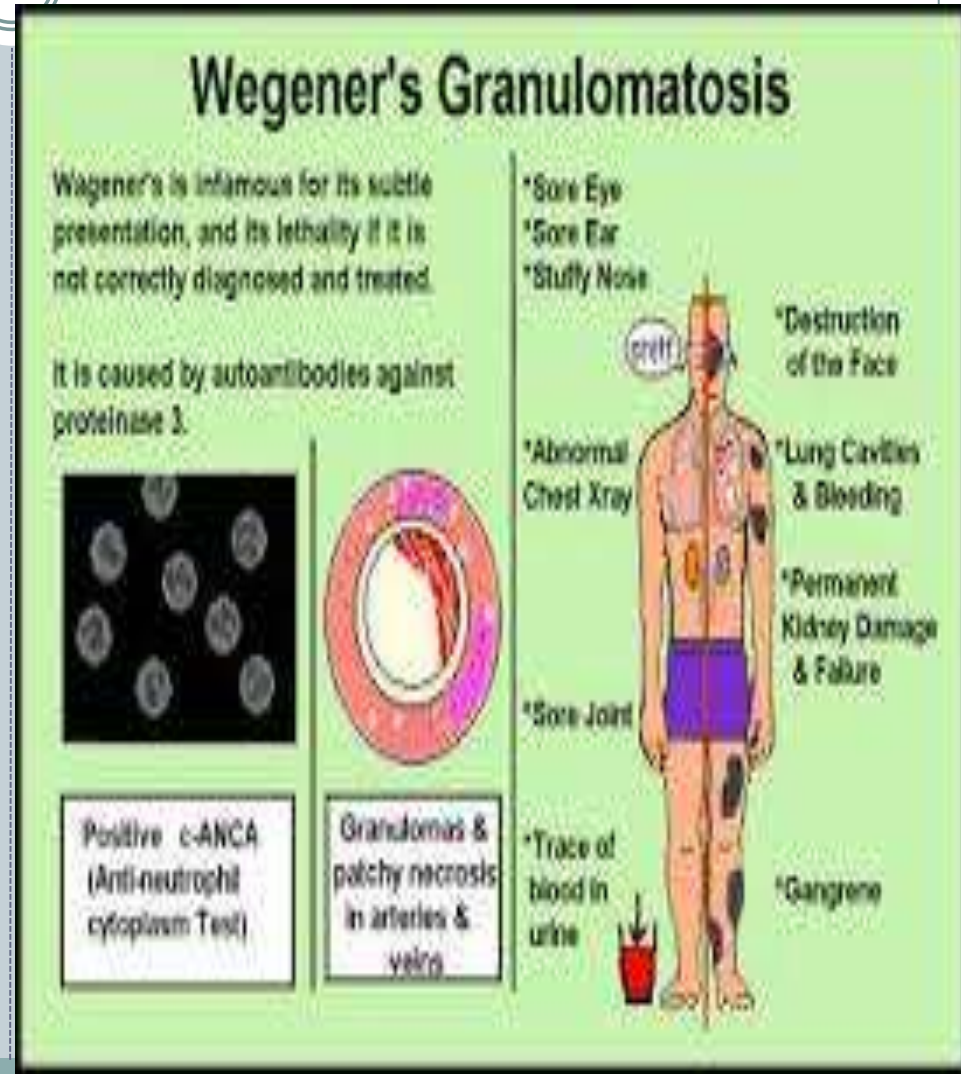

Wegener's Granulomatosis



- If no renal involvement it is called LIMITED Wegeners – but kidneys usually get involved later.
- Lung biopsy has highest yield.
- More common in people with alpha-1 antitrypsin deficiency → which inhibits PR₃
- Rx: STEROIDS + CYCLOPHOSPHAMIDE .
- Plasmapheresis is not established - may or may not be used initially depending on severity
- 25% will relapse → REPEAT ABOVE TREATMENT and give Methotrexate OR Azathioprine to maintain remission.

Microscopic polyangitis

- Necrotizing vasculitis, glomerulonephritis, and pulmonary capillaritis.
- NO GRANULOMAS on biopsy.
- Lungs are involved only 50% of the time
- Can also cause GI vasculitis , cutaneous vasculitis and Mononeuritis complex.
- Rx: STEROIDS + IMMUNOSUPPRESSANT.
Plasmapheresis is not established – may or may not be used depending on severity.
- Relapse also occurs – 35% of the time – treated the same – repeat and give maintenance therapy with MTX or Azathioprine



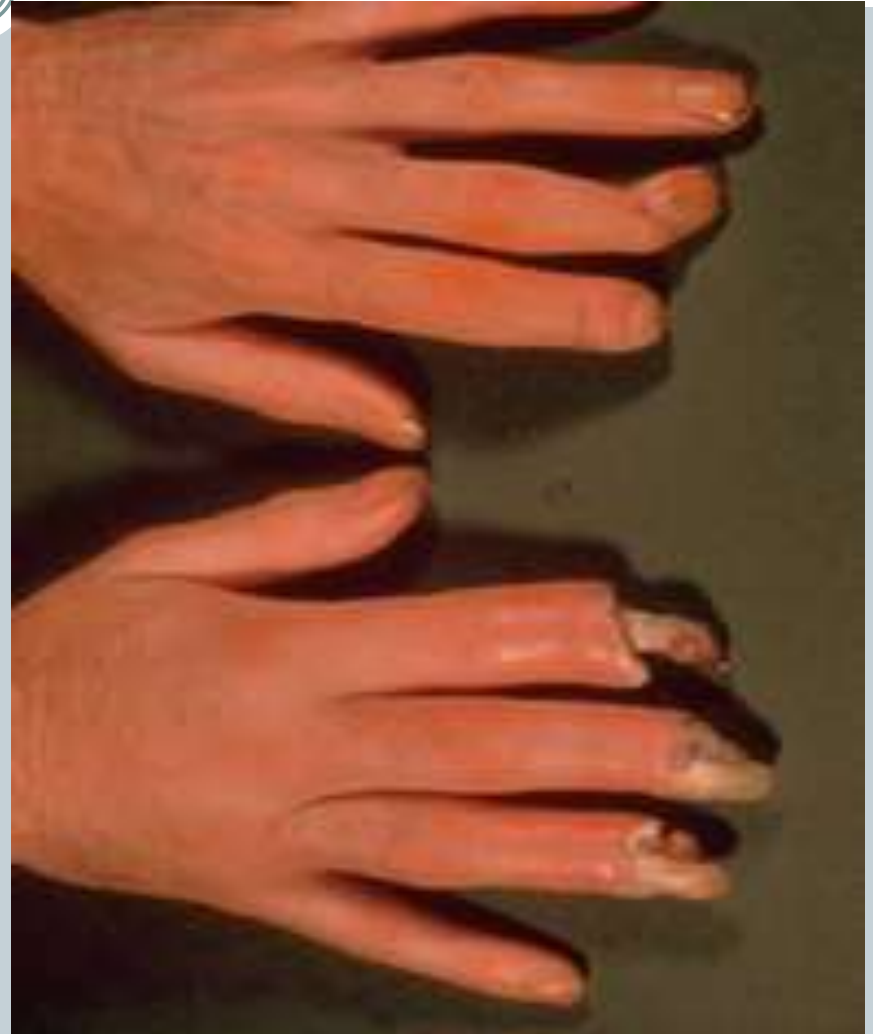

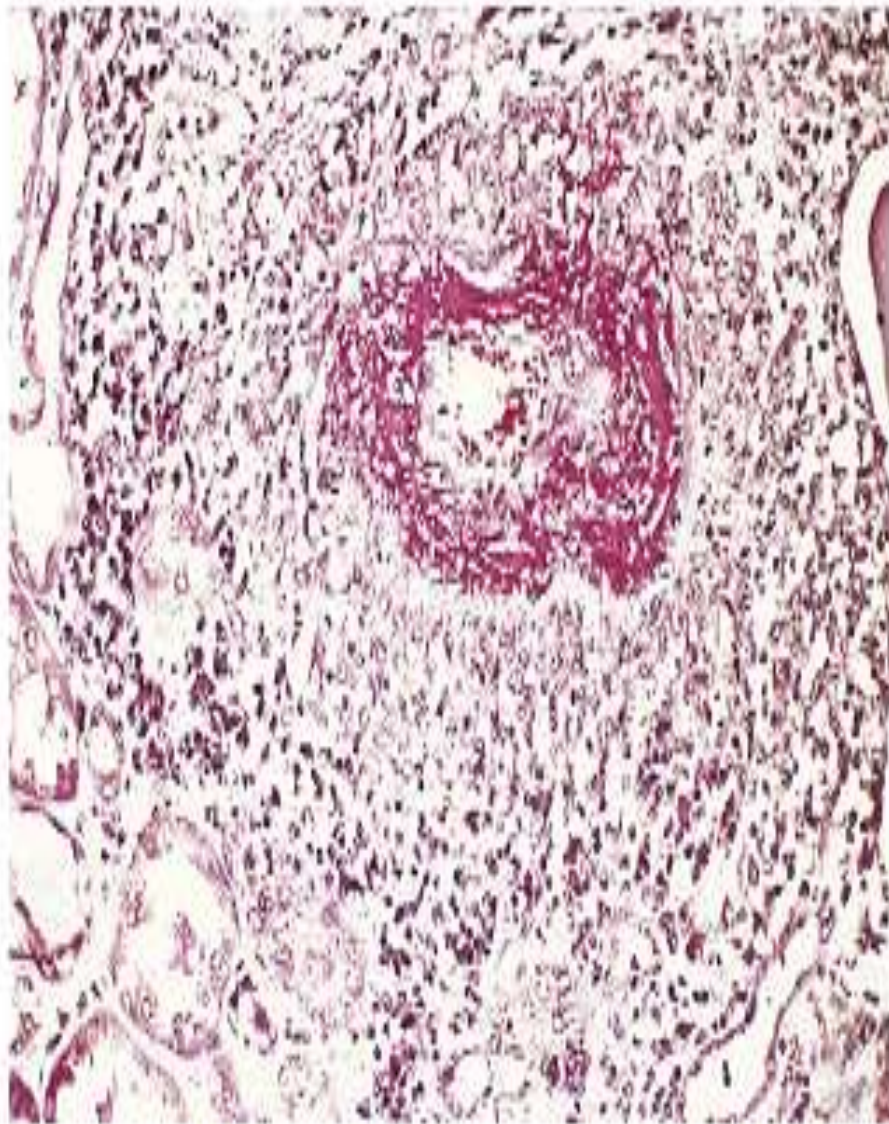

Figure 23.2 Renal interlobular artery with fibrinoid necrosis from a patient with microscopic polyangiitis (Masson trichrome stain).



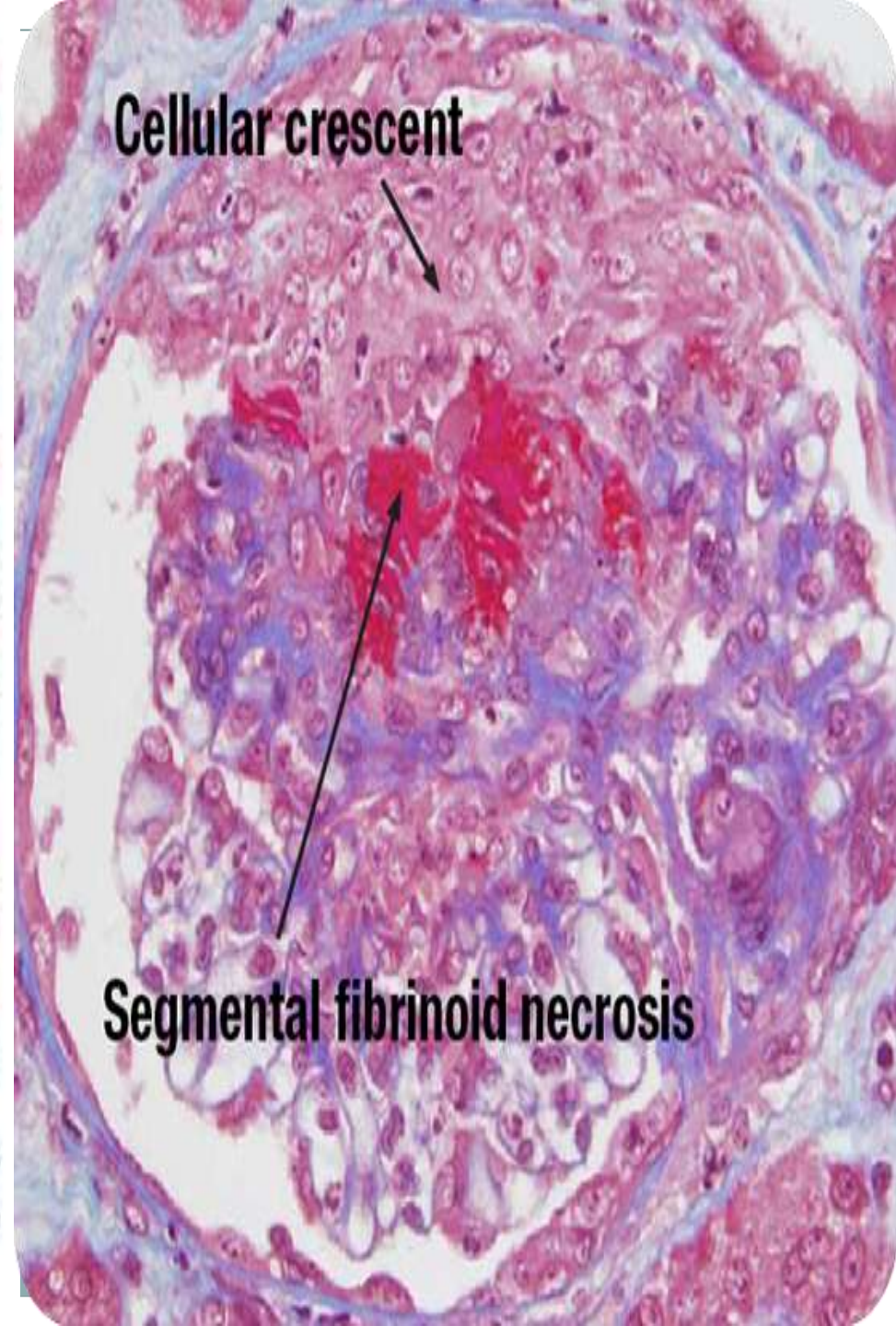

Cellular crescent

Segmental fibrinoid necrosis

Churg Strauss Syndrome



- Small vessel vasculitis with focal segmental necrotizing GN.
- Rare “allergic state” with systemic inflammation associated with Asthma, Hypergammaglobulinemia, RF+, raised IgE levels, and EOSINOPHILS
- Symptoms: Lung involvement dominates and may precede others by years: Cough, infiltrates, severe asthma, 1/3 have pleural effusions – high in eosinophils.
- GN (45%), Rhinitis, mononeuritis, Skin involvement (50%), GI vasculitis and Cardiovascular inflammation resulting in **MI (most frequent cause of death in Churg Strauss)**

Churg Strauss....

- Kidney biopsy usually does not show granuloma or eosinophils (granulomas and eosinophils are present in lung and elsewhere) . Do blood tests for IgE, Eosinophils.
- Rx: similar: **STERIODS + IMMUNOSUPPRESSANTS**



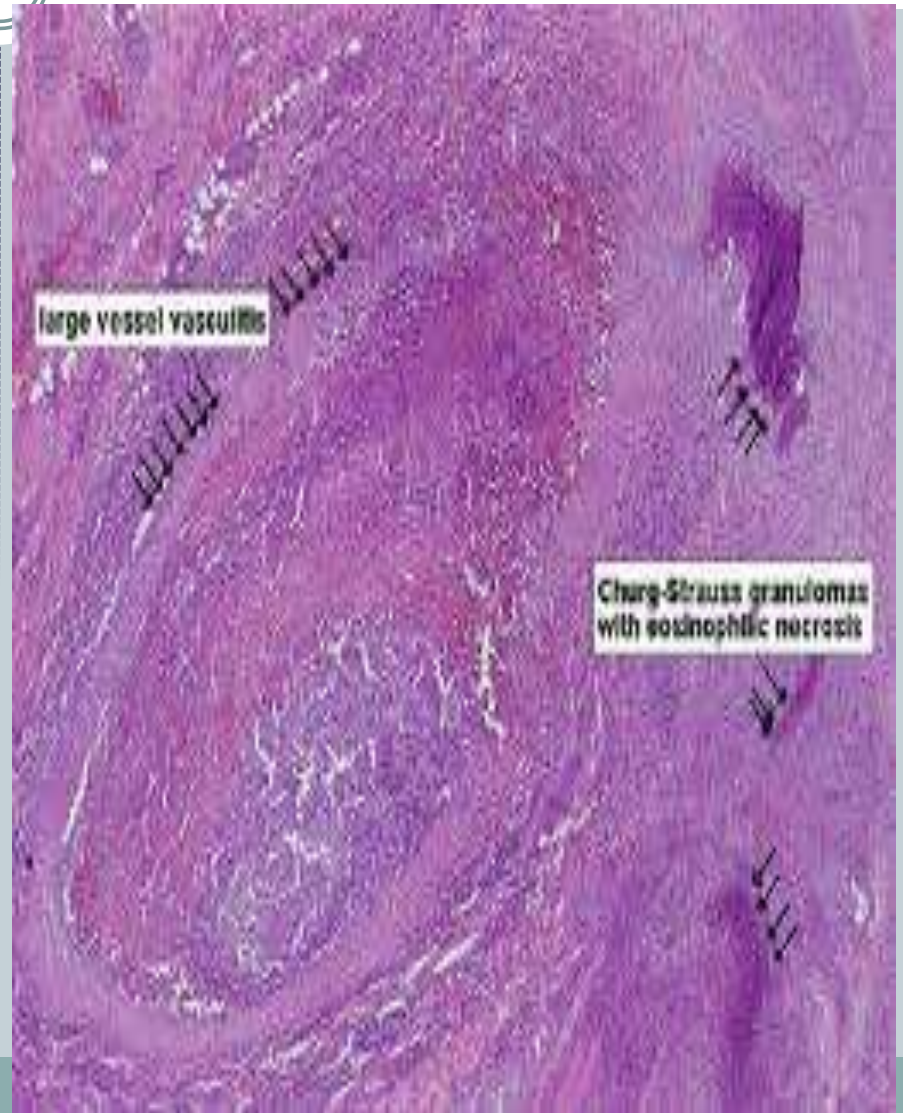

Goodpasture's syndrome



- Autoimmune disease with Abs against the “ $\alpha 3$ NC1 domain of TYPE IV COLLAGEN” on the basement membrane.
- This epitope becomes ‘exposed’ by infections, lithotripsy, smoking, solvents, and oxidants
- 10-15% also have p-ANCA abs against Myeloperoxidase (MPO) – a vasculitis variant which has good prognosis.
- Genetics: HLA DR2, DQ

Goodpasture's syndrome...



- **Bimodal Age distribution:**

- Men in late 20s
- Men and women 60-70s

Young Men in 20s:

- Explosive, sudden onset.
- Sudden anemia
- More lung involvement than in older age group
- Hemoptysis - specially if smokers
- Dyspnea,
- Hematuria
- Better prognosis than older age group

Older Age Group: 60-70s , M and F

- Prolonged asymptomatic renal injury
- May present with oliguria – Poor prognosis
- Lung disease may range from mild dyspnea to outright pulmonary hemorrhage
- Urgent kidney biopsy if we suspect this disease and there are mild or no lung signs

Goodpasture's syndrome...



DIAGNOSIS:

Renal Biopsy:

- Focal (<50% glomeruli affected)
- or segmental (glomeruli tuft involved in segments)

Linear Immunofluorescence staining
Anti GBM Abs against $\alpha 3$ -NC1-Collagen IV

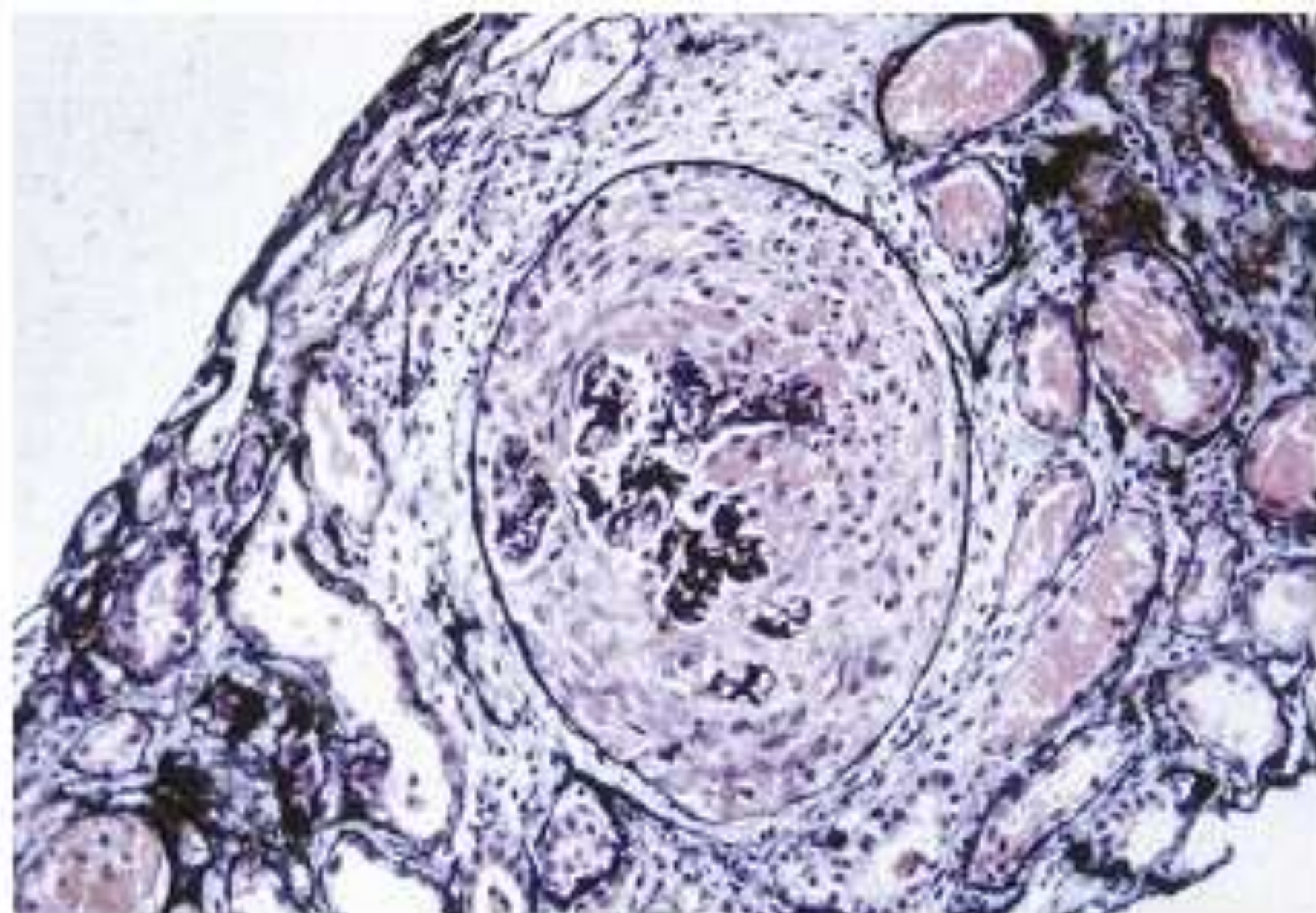

Figure 21.2 Renal biopsy from a patient with Goodpasture disease showing acute crescentic glomerulonephritis (*silver stain*).

Goodpasture's: Linear immunofluorescence

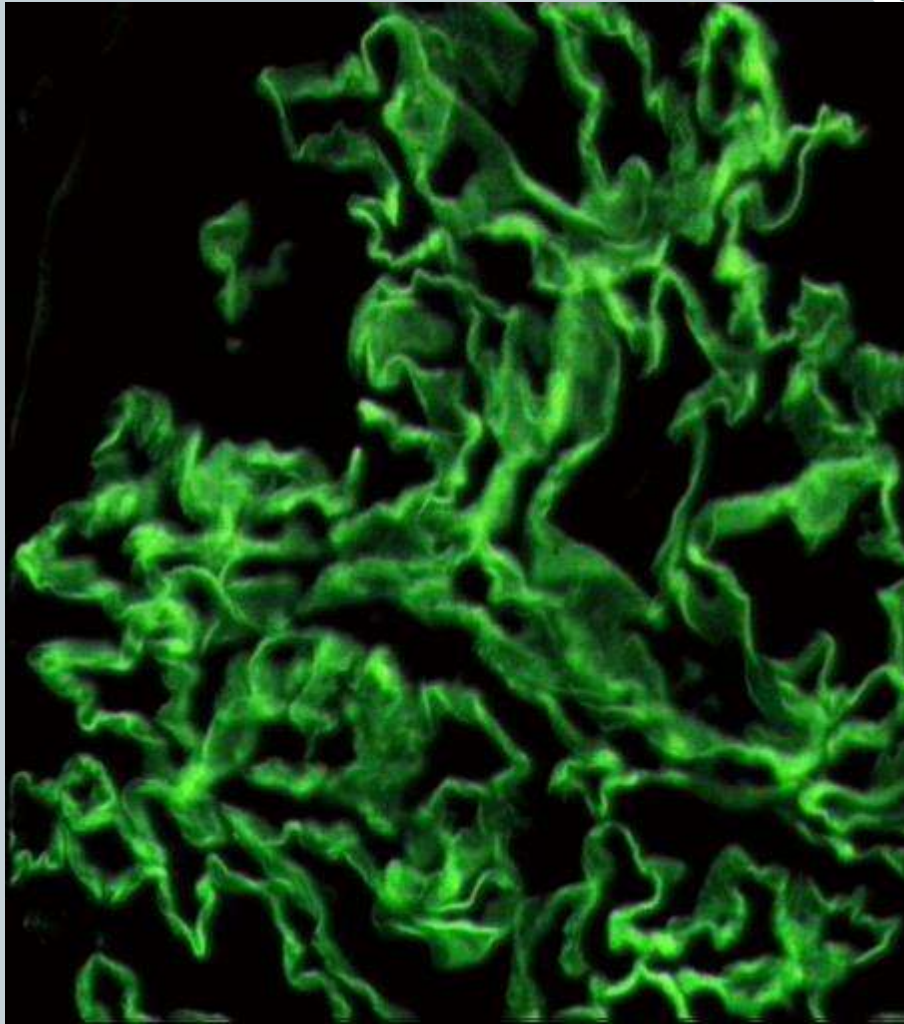

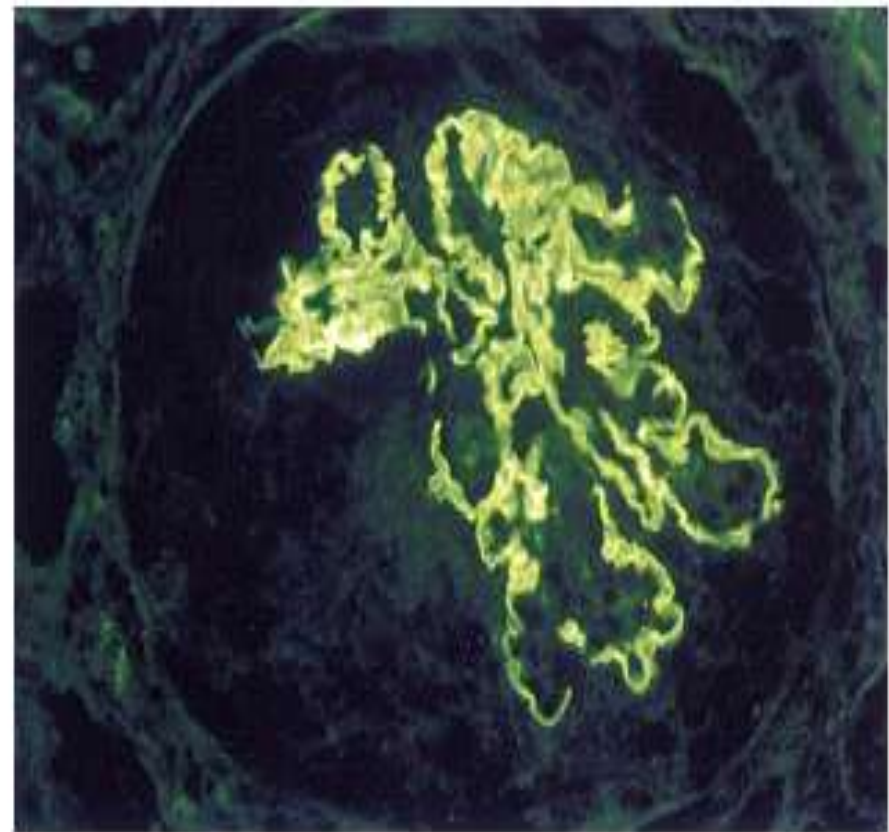

Figure 21.3 Renal biopsy from a patient with Goodpasture disease. Immunofluorescence microscopy shows linear deposition of immunoglobulin G along the glomerular basement membrane.

Table 21.1 Initial Treatment of Goodpasture Disease

Plasma exchange	Daily 4-L exchange for 5% human albumin solution. Use 300-600 mL fresh plasma within 3 days after invasive procedure (e.g., biopsy) or in patients with pulmonary hemorrhage. Continue for 14 days or until antibody levels are fully suppressed. Withhold if platelet count is $<70,000/\mu\text{L}$, fibrinogen <1 g/L or hemoglobin is <9 g/dl. Watch for coagulopathy, hypocalcemia, and hypokalemia.
Cyclophosphamide	Daily oral dosing at 2-3 mg/kg/day (round down to nearest 50 mg; use 2 mg/kg/day in patients >55 years). Stop if white cell count is $<4 \times 10^9/\text{mL}$, and restart at lower dose when count increases to $>4 \times 10^9/\text{mL}$. Pulsed IV cyclophosphamide has not been tested formally, but is equivalent in ANCA associated vasculitis.
Prednisone	Daily oral dosing at 1 mg/kg/day (maximum, 60 mg). Reduce dose weekly to 20 mg by week 6, and then more slowly. There is no evidence of benefit of IV methylprednisolone, and it may increase infection risk (possibly use it if plasma exchange not available).
Prophylactic treatments	Use oral nystatin and amphotericin (or fluconazole) for oropharyngeal fungal infection. Use histamine 2 blocker or proton-pump inhibitor for steroid-promoted gastric ulceration. Use low-dose cotrimoxazole for PCP.

Goodpasture's syndrome





Signs of Poor Prognosis:

- Biopsy shows >50% crescent and advanced fibrosis, (specially seen in long standing asymptomatic disease in older pts.)
- Cr > 6.8 mg/dl
- Oliguria
- If needs urgent dialysis at presentation → may not even respond to plasmapheresis or steroids

Goodpasture's ... treatment and prognosis

- Even if kidney disease does not respond to plasmapheresis – lung disease does and it can be lifesaving.
- Kidney transplant can be considered – but wait 6 months for antibodies to clear out.
- Disease recurs in transplanted Alport pt. (they lack α_3, α_5 chain).

Dr Goodpasture, 1919



Lupus Nephritis

Classification of SLE with Reference to Glumerulonephritis

Class	Renal Histology (type of lupus nephritis)	Prognosis for Renal Function
I	Minimal mesangial	Excellent
II	Mesangial proliferative	Good
III	Focal	Moderate
IV	Diffuse	Moderate-Poor
V	Membranous	Moderate
VI	Advanced sclerosing	Poor

Lupus Nephritis



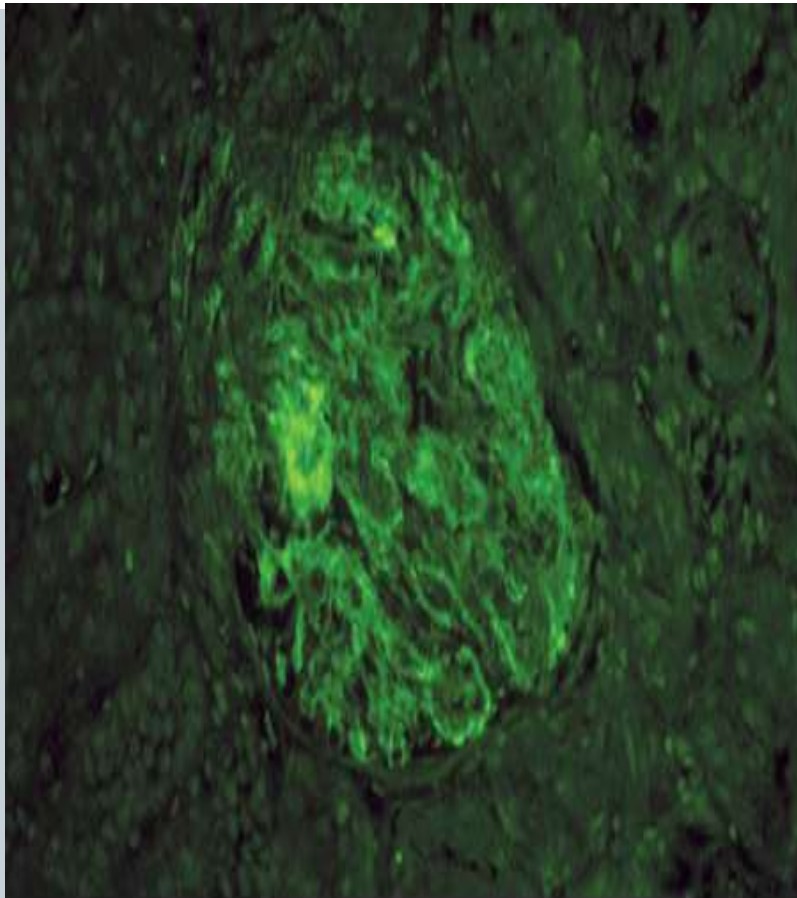

Source: Fauci AS, Kasper DL, Braunwald E, Hauser SL, Longo DL, Jameson JL, Loscalzo J: *Harrison's Principles of Internal Medicine*, 17th Edition: <http://www.accessmedicine.com>

Copyright © The McGraw-Hill Companies, Inc. All rights reserved.

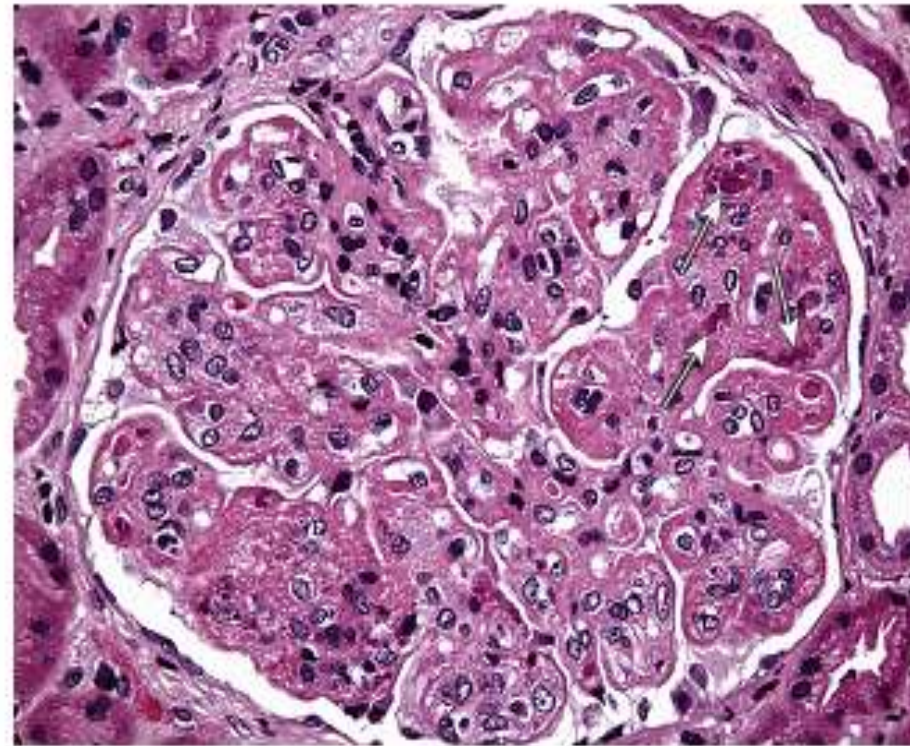

Figure 24.2 Class IV lupus nephritis: A representative glomerulus shows global narrowing or obliteration of its capillary lumina by endocapillary proliferation, including infiltrating leukocytes. The glomerular capillary walls are thickened by eosinophilic material, forming wire loops. Rounded basophilic structures ("hematoxylin bodies," arrows) represent extruded nuclei altered by binding to antinuclear antibody. (Hematoxylin and eosin, $\times 400$).

Table 24.3 Treatment Options for Lupus Nephritis, Stratified by International Society of Nephrology Classification and Phase of Therapy

Class	Induction Phase	Maintenance Phase
Class I* Class II	Conservative, nonimmunomodulatory therapy (e.g., RAAS blockade)	Conservative, nonimmunomodulatory therapy (e.g., RAAS blockade)
Class III* Class IV	Pulse IV steroids followed by tapering doses of oral steroids and IV cyclophosphamide 0.75-1.0 g/m ² IV monthly for 6 doses or IV cyclophosphamide 500 mg IV every 2 wk for 6 doses or MMF 2000-3000 mg/day for 6 mo	Lowest tolerable amount of oral steroids and MMF 2000 mg/day for 6 mo, then 1500 mg/day for 3-6 mo, then 1000 mg/day afterward assuming stable disease or Azathioprine 2.0 mg/kg/day for 6 mo, then 1.5 mg/kg/day for 3-6 mo, then 1.0 mg/kg/day afterward assuming stable disease
Class V	Pulse IV steroids followed by tapering doses of oral steroids and IV cyclophosphamide 0.75-1.0 g/m ² IV monthly for 6 doses or Cyclosporine (dose adjusted to goal trough level 125-200 mcg/L) or Tacrolimus (dose adjusted to goal trough level 5-10 mcg/L) or MMF 2000-3000 mg/day for 6 mo	Lowest tolerable amount of oral steroids and MMF 2000 mg/day for 6 mo, then 1500 mg/day for 3-6 mo, then 1000 mg/day afterward assuming stable disease or Azathioprine 2.0 mg/kg/day for 6 mo, then 1.5 mg/kg/day for 3-6 mo, then 1.0 mg/kg/day afterward assuming stable disease
Class VI	Conservative, nonimmunomodulatory therapy (e.g., RAAS blockade) with preparation for kidney replacement therapy	Not applicable

Uremic Lung / Uremic Pulmonary Edema



- Occurs in severe renal failure, ESRD , specially when HTN also present.
- There is increase in pulmonary capillary permeability due to uremia effects – causing protein rich fluid to enter the lungs from the capillaries – causes Uremic Pulmonary Edema.
- CXR shows perihilar edema, though peripheries are clear.

• **DIALYSIS**

Bat-Wing lung



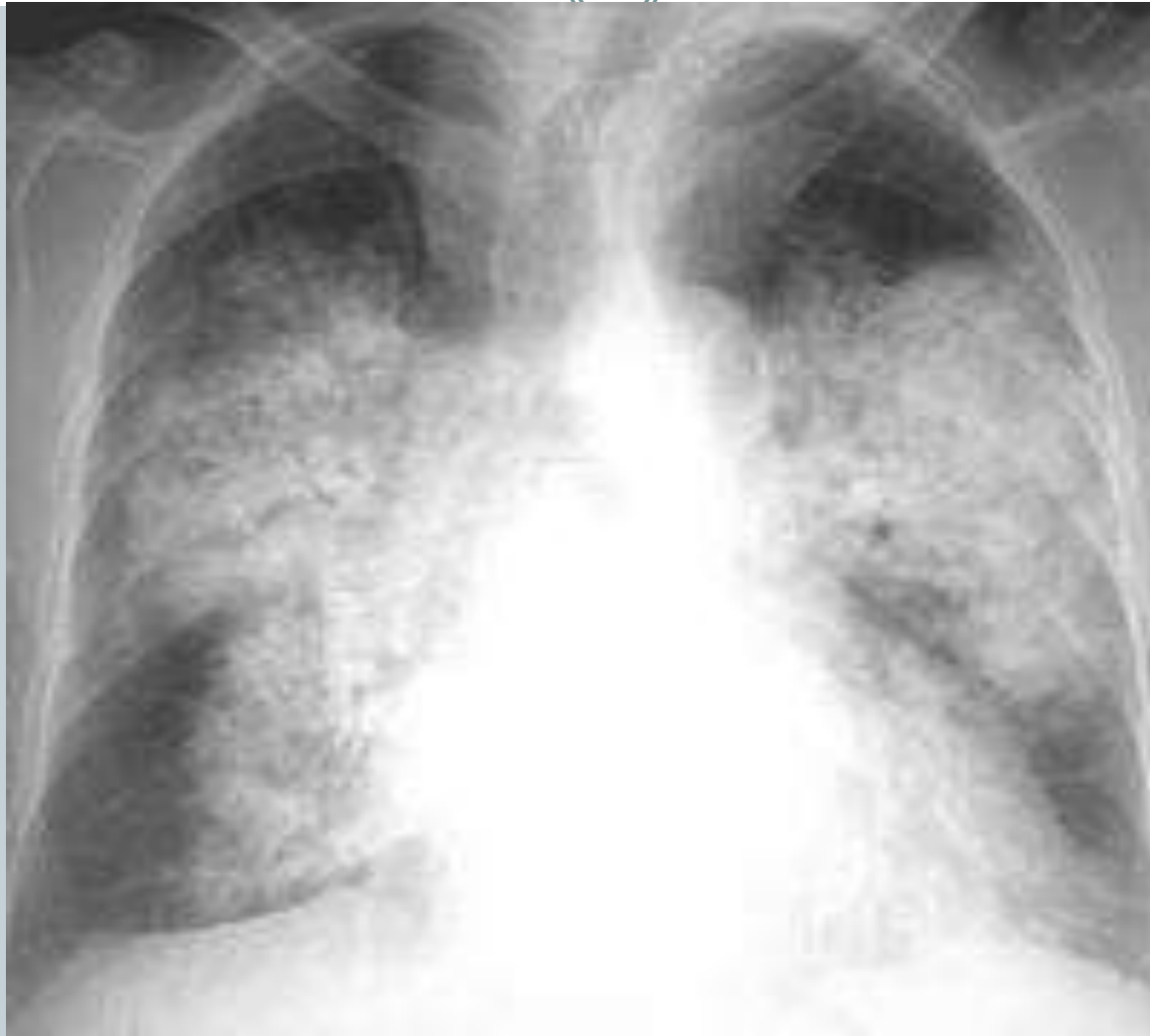

Post-Infectious GN



Table 22.1 Infectious Agents Most Frequently Associated With Glomerulonephritis

Bacteria

Streptococcus
Staphylococcus
Pneumococcus
Enterobacteriaceae
Salmonella typhi
Meningococcus
Treponema pallidum
Brucella
Leptospira
Yersinia
Rickettsia
Legionella

Viruses

Hepatitis B
Hepatitis C
Echovirus
Adenovirus
Coxsackievirus
Cytomegalovirus
Epstein-Barr virus
Enteroviruses
Measles
Mumps
Varicella
Rubella

A 2008 American study identified bacteria causing glomerulonephritis were more frequently *Staphylococcus* (46%), *Streptococcus* (16%), and gram-negative organisms. The most common sites of infection were the upper respiratory tract (23%), skin (17%), lung (17%), and heart valves (11.6%). Chronic glomerulonephritis developed in 25% of patients.

Post-Infectious GN

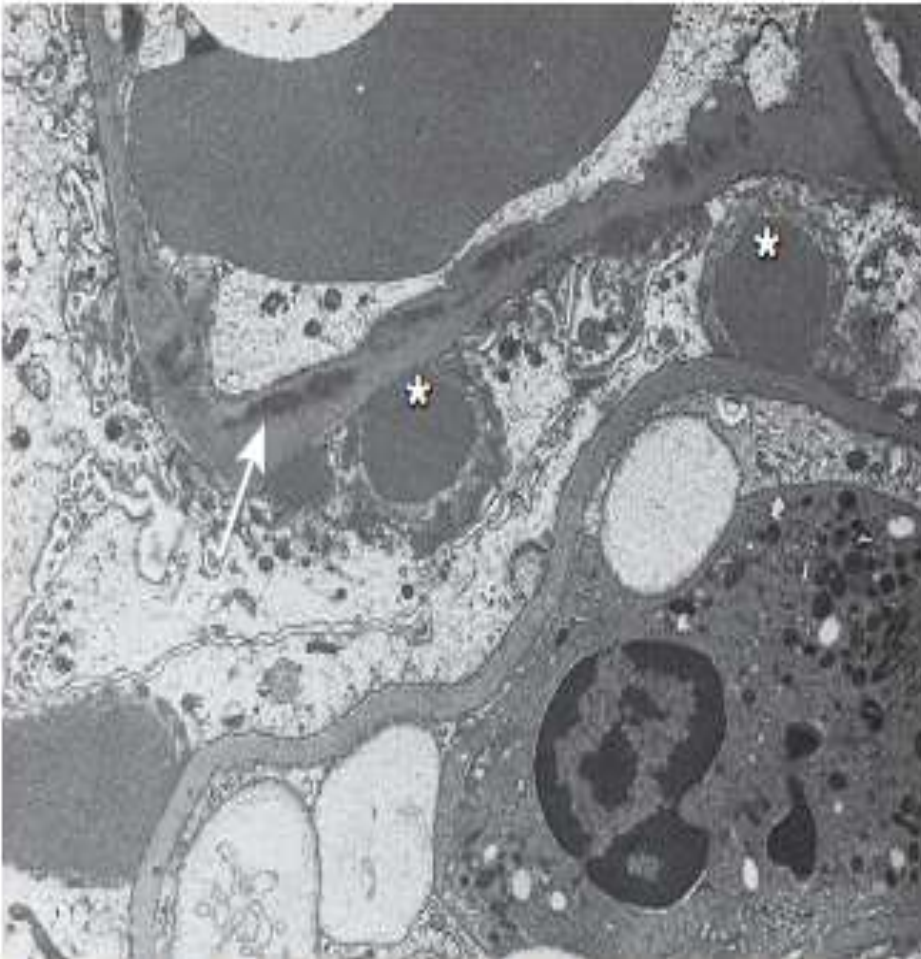

Figure 22.3 Acute poststreptococcal glomerulonephritis. Electron microscopy discloses typical humps (asterisks) and intramembranous immune complexes (arrow).

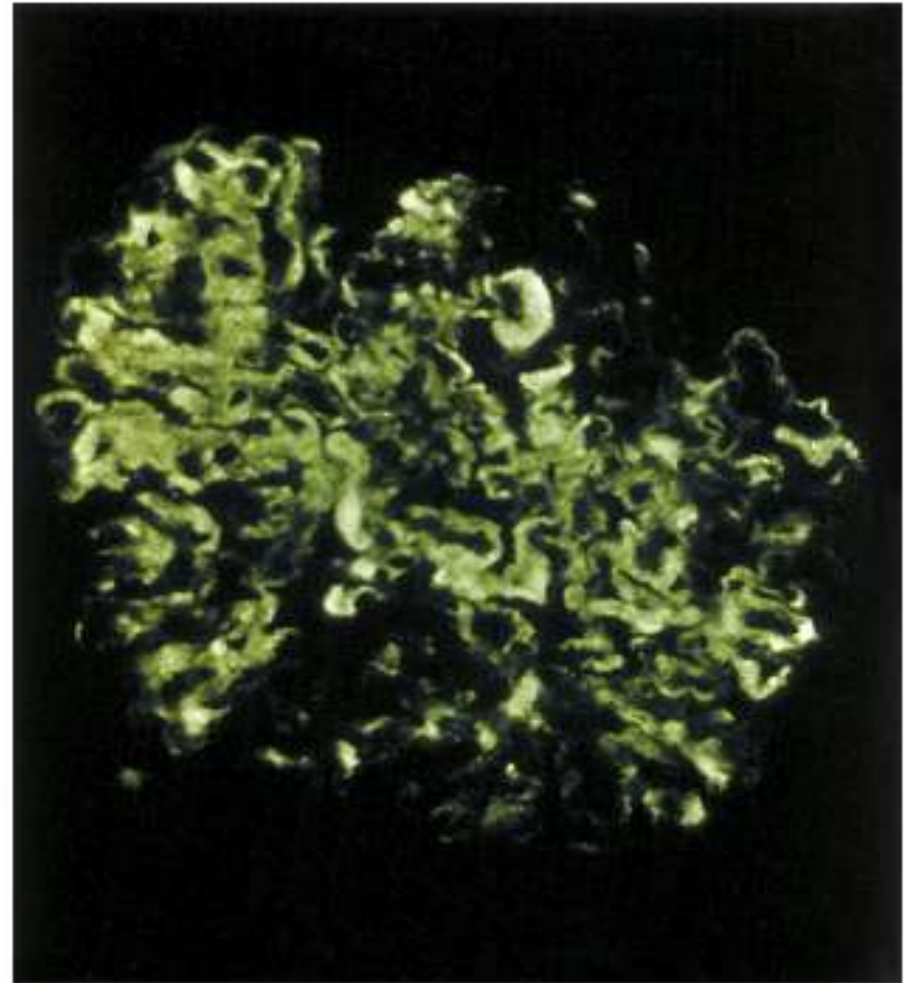

Figure 22.4 Acute poststreptococcal glomerulonephritis. Immunofluorescence with an anti-C3 antiserum discloses widespread "garland-type" C3 labeling, mostly along the glomerular basement membranes.

Cont.,

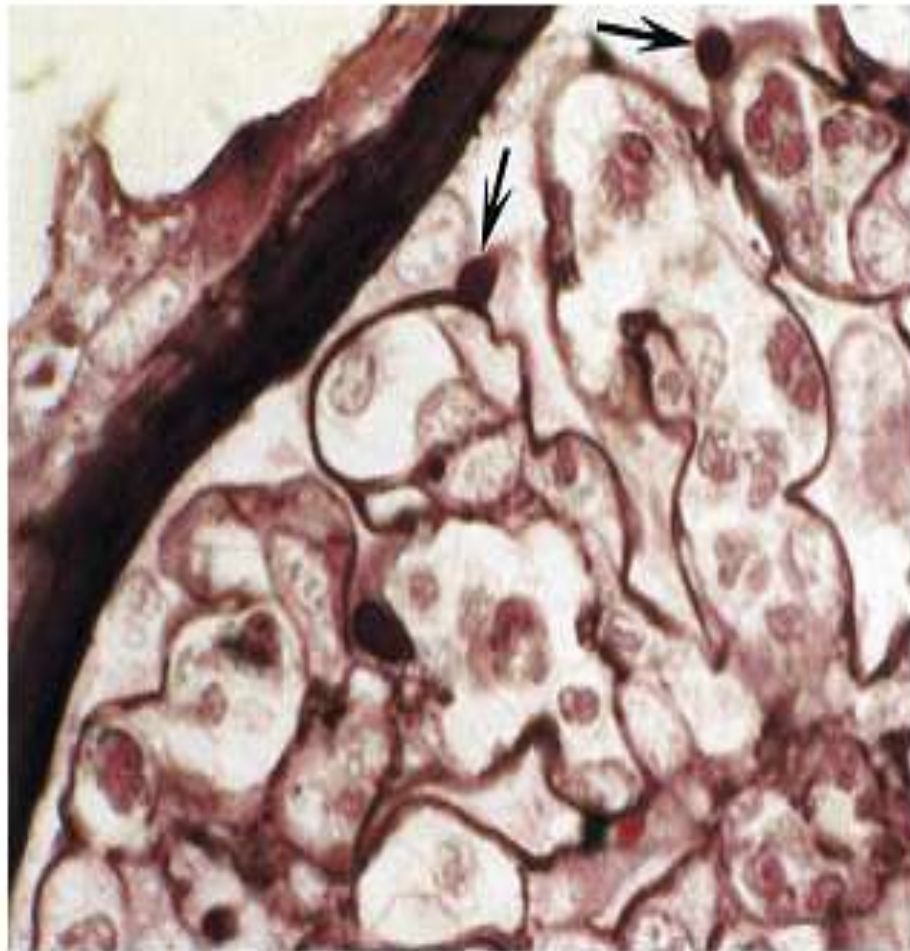

Figure 22.2 Acute poststaphylococcal glomerulonephritis. Typical humps on the outer aspect of the glomerular basement membranes (arrows). Silver methenamine staining was used.

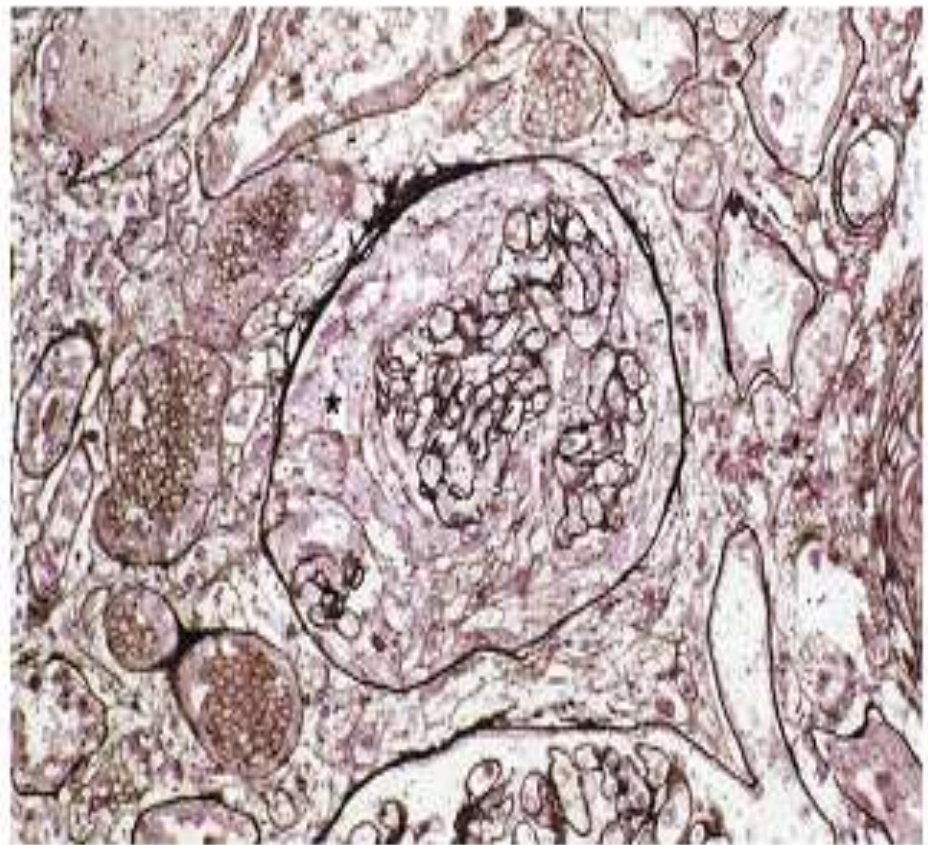

Figure 22.5 Crescentic glomerulonephritis complicating a case of bacterial endocarditis in an elderly patient with urinary tract infection due to *Enterococcus faecalis*. A circumferential crescent (asterisk) surrounds the remaining glomerular tuft. Silver methenamine staining was used.

Poor prognostic criteria





- Poor general health because of malnutrition or cirrhosis.
- Patients with septicemia and those whose sites of infection include visceral abscesses, empyema, meningitis, or endocarditis .
- Older patients and in those with purpura.
- Initial presentation with nephrotic syndrome, a serum creatinine above ~2.7 mg/dl.
- The presence of crescents and interstitial fibrosis on kidney biopsy .
- Persistently low serum complement .



There are characteristic intraglomerular fibrin thrombi, with a chunky pink appearance. The remaining portion of the capillary tuft shows corrugation of the glomerular basement membrane due to ischemia.



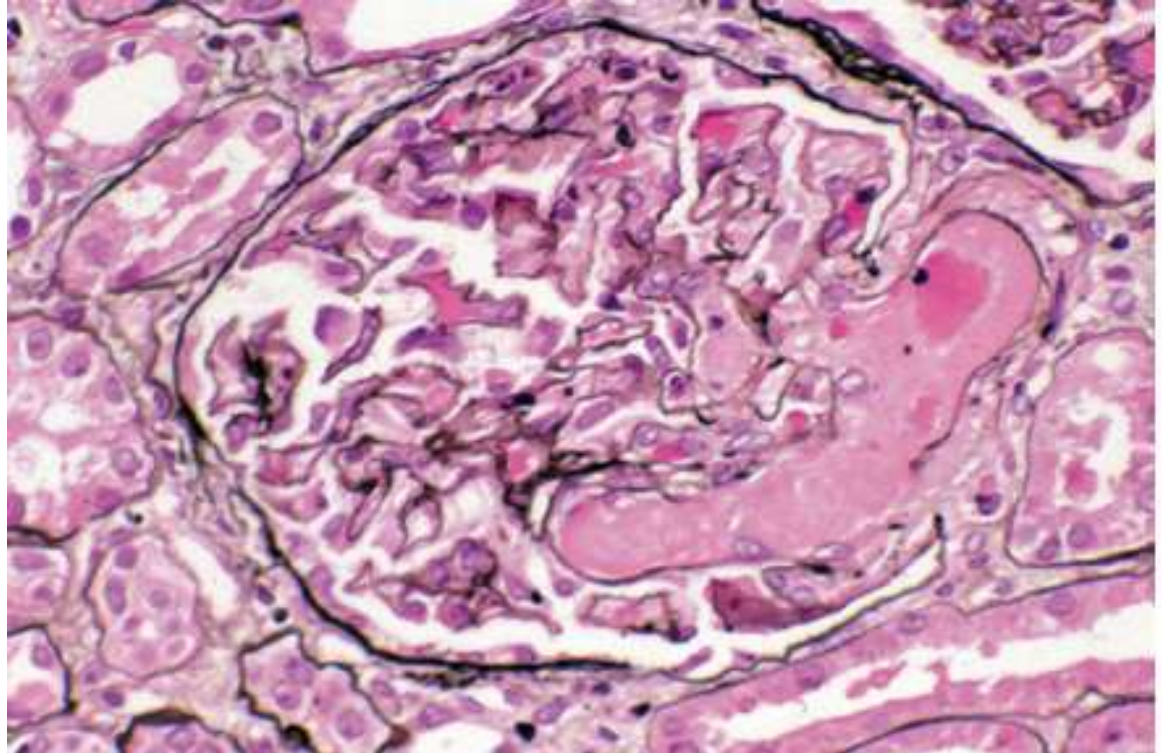

Source: Fauci AS, Kasper DL, Braunwald E, Hauser SL, Longo DL, Jameson JL, Loscalzo J. *Harrison's Principles of Internal Medicine*, 17th Edition: <http://www.accessmedicine.com>
Copyright © The McGraw-Hill Companies, Inc. All rights reserved.

Hemolytic Uremic Syndrome

Type I is the result of a monoclonal Ig, usually (IgM) or, less frequently, (IgG), (IgA), or light chains.

Types II and III (mixed cryoglobulinemia) contain rheumatoid factors (RFs), which are usually IgM and, rarely, IgG or IgA. These RFs form complexes with the (Fc) portion of polyclonal IgG. The actual RF may be monoclonal (in type II) or polyclonal (in type III) Ig.

Cryoglobulinemic Glomerulonephritis and Vasculitis

Increased cells and cryoglobulin deposits in glomerulus by light microscopy



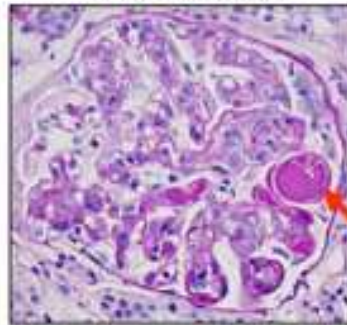

Cryoglobulin deposition in glomerulus by immunofluorescence microscopy



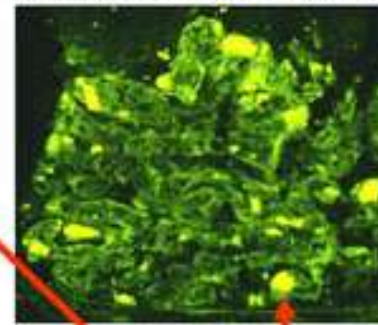

Cryoglobulin deposition in small artery with vasculitis



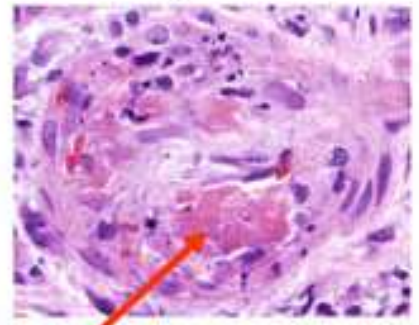

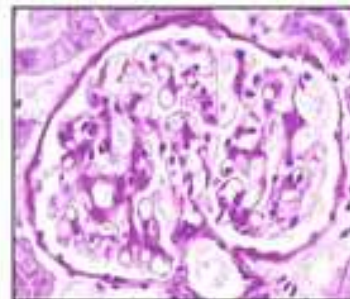

Normal glomerulus for comparison

Cryoglobulin deposits

Cryoglobulinemia

THERAPEUTIC STRATEGIES OF MIXED CRYOGLOBULINEMIA SYNDROME (3)

PATIENT CLINICO-SEROLOGICAL AND VIROLOGICAL WORK-UP



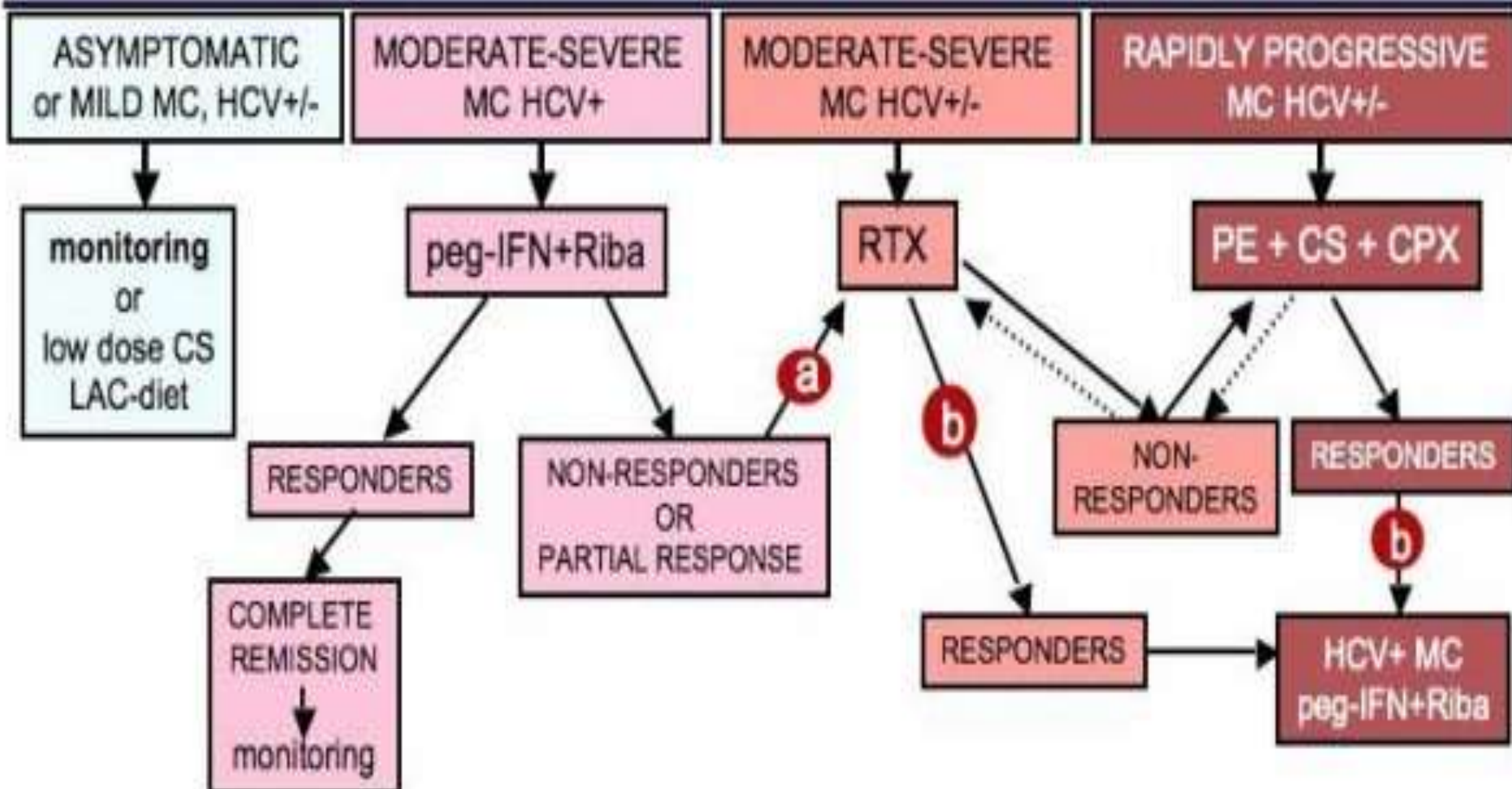

IgA nephropathy





- Presentations:
 1. Episodic gross hematuria
 2. Asymptomatic microscopic hematuria
 3. Nephrotic syndrome
 4. AKI
 5. Other: HTN-CKD

IgA nephropathy(HSP)



Table 20.1 Oxford Classification of Immunoglobulin A Nephropathy

Histologic Variable	Definition	Score
Mesangial hypercellularity	Mesangial hypercellularity score defined by the proportion of glomeruli with mesangial hypercellularity	M0 ≤ 0.5 M1 > 0.5
Endocapillary hypercellularity	Hypercellularity because of increased number of cells within glomerular capillary lumina, causing narrowing of the lumina	E0 absent E1 present
Segmental glomerulosclerosis	Any amount of the tuft involved in sclerosis, but not involving the whole tuft or the presence of an adhesion	S0 absent S1 present
Tubular atrophy/interstitial fibrosis	Percentage of cortical area involved by the tubular atrophy or interstitial fibrosis, whichever is greater	T0 0% to 25% T1 26% to 50% T2 $> 50\%$

Note: Scoring should be assessed on period acid-Schiff-stained sections.

IgA nephropathy(HSP)

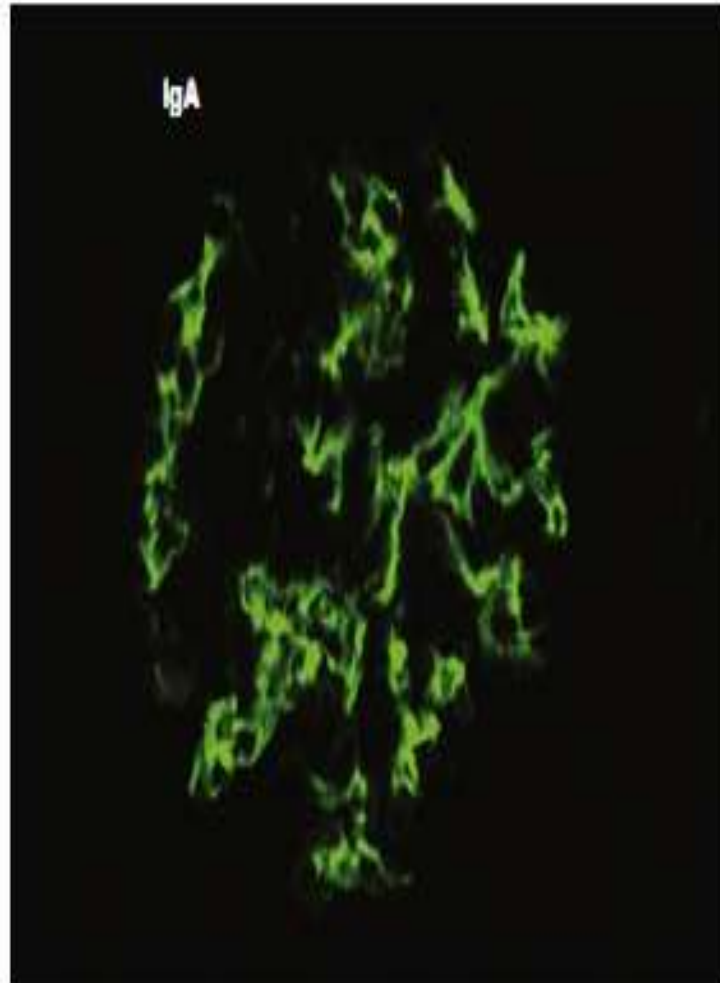

Figure 20.2 Kidney biopsy showing immunofluorescent staining for mesangial immunoglobulin A.

Table 20.3 Treatment Recommendations for Immunoglobulin A Nephropathy According to Clinical Features

Clinical Presentation	Recommended Treatment
Recurrent gross hematuria	No specific treatment—no role for antibiotics or tonsillectomy
Proteinuria <0.5 g/24 h \pm microscopic hematuria	No specific treatment—no role for tonsillectomy
Proteinuria >0.5 g/24 h \pm microscopic hematuria	<p>Step 1: Maximally tolerated renin-angiotensin blockade with ACE inhibitor and/or ARB</p> <p>Step 2: If proteinuria remains >0.5 g/24 h, then consider immunosuppression</p> <p>Little convincing evidence for any particular agent but options include:</p> <ul style="list-style-type: none"> Fish oil Corticosteroids Mycophenolate mofetil
Acute kidney injury	
Acute tubular necrosis	Supportive measures for acute tubular necrosis
Crescentic IgAN (with little or no chronic damage)	<p><u>Induction</u> (~8 weeks)</p> <ul style="list-style-type: none"> Prednisolone 0.5 to 1 mg/kg/day Cyclophosphamide 2 mg/kg/day <p><u>Maintenance</u></p> <ul style="list-style-type: none"> Prednisolone in reducing dosage Azathioprine 2.5 mg/kg/day
Nephrotic syndrome	
With minimal change on light microscopy	Prednisolone 0.5 to 1 mg/kg/day for ≤ 8 weeks

Facts to keep in mind





- Pulmonary Renal syndromes are diverse and can be **FATAL**.
- If bleeding is occurring from both the lungs and kidneys then these patients need to be in the ICU and get treatment FAST otherwise they will die.
- In difficult cases with vague symptoms, sometimes an early renal biopsy can make all the difference

على قدر الهدف يكون الانطلاق

ففي

" طلب الرزق قال: " فامشوا

" وللصلاة قال: " فاسعوا

" وللجنة قال: " وسارعوا

" وأما إليه فقال: " ففروا إلى الله

THANK YOU